

**ON WITH LIFE**  
BRAIN INJURY + STROKE + NEURO

**Strength After Stroke: A Person Served Perspective**

Brian Clark, Stroke Survivor  
Dave Anders, Clinical Director

SMALL STEPS. GIANT STRIDES.

1

---

---

---

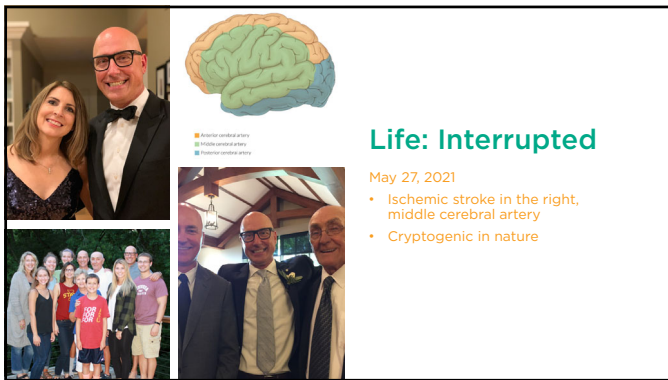
---

---

---

---

---



**Life: Interrupted**

May 27, 2021

- Ischemic stroke in the right, middle cerebral artery
- Cryptogenic in nature

2

---

---

---

---

---

---

---

---



**Strength After Stroke**

"Don't Count the Days, Make the Days Count!" - Muhammad Ali

"Be Humble, Stay Hungry, always Hustle" - Brad Lomenick, author

3

---

---

---

---

---

---

---

---



4

---

---

---

---

---

---

---

---



5

---

---

---

---

---

---

---

---